MOTAM SURESH

09/09/2020 17:27:58

38 Years

Male

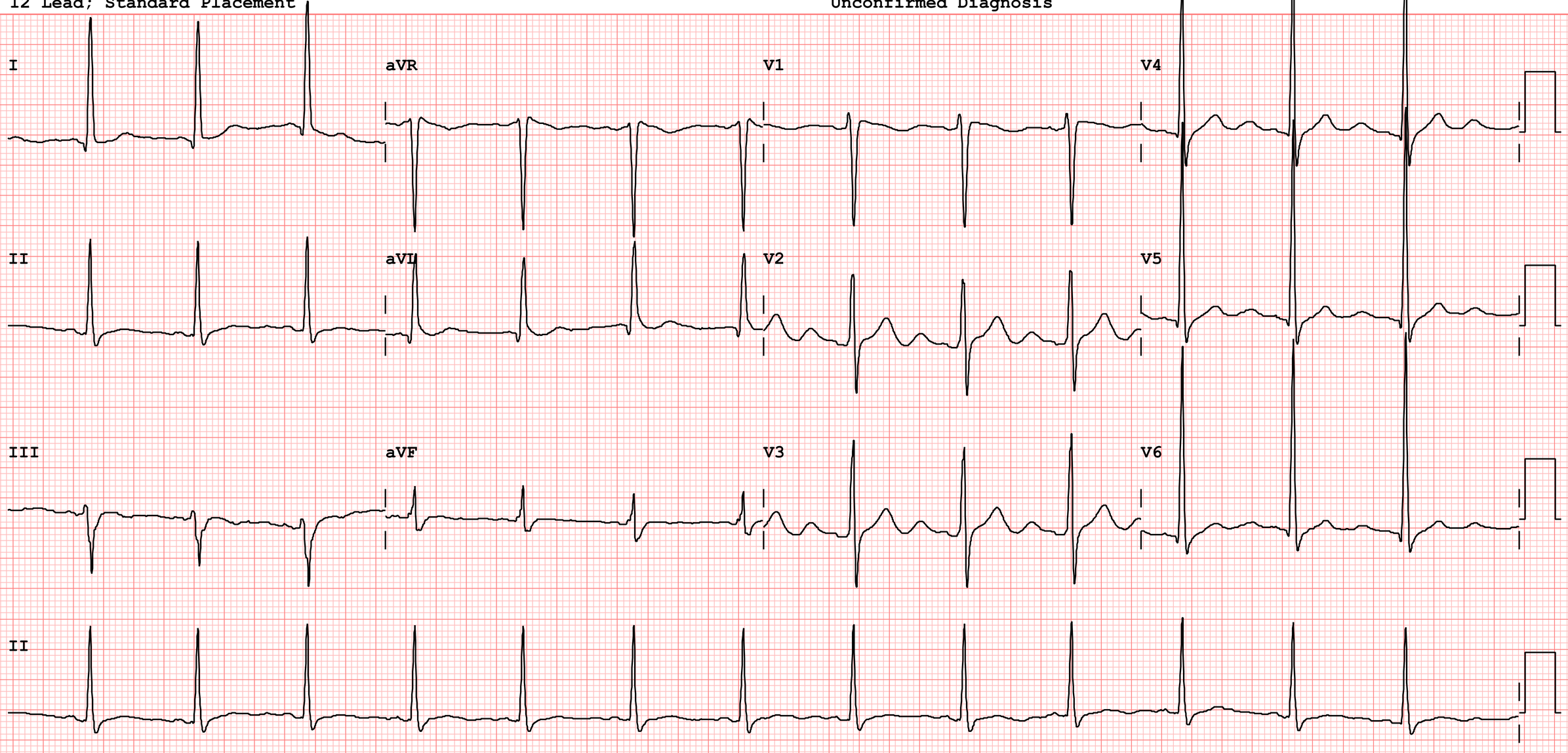
SRINIVASA HEART CENTRE,HNK,WGL.

Rate	83	. SINUS RHYTHM.....normal P axis, V-rate 50- 99
RR	723	. PROBABLE LEFT ATRIAL ENLARGEMENT.....P >50mS, <-0.10mV V1
PR	124	. ABNORMAL R-WAVE PROGRESSION, EARLY TRANSITION.....QRS area>0 in V2
QRSD	113	. LEFT VENTRICULAR HYPERTROPHY.....multiple voltage criteria
QT	366	. ANTERIOR ST ELEVATION, PROBABLY DUE TO LVH.....ST >0.20 mV in V1-V4 & LVH
QTcB	430	. BASELINE WANDER IN LEAD(S) V2,V4,V5,V6
QTcF	408	
--AXIS--		
P	-31	
QRS	0	
T	9	

- ABNORMAL ECG -

12 Lead; Standard Placement

Unconfirmed Diagnosis



Device:

Speed: 25 mm/sec

Limb: 10 mm/mV

Chest: 10.0 mm/mV

F 60~ 0.15-150 Hz

100B CL

P?